

FIG. 1

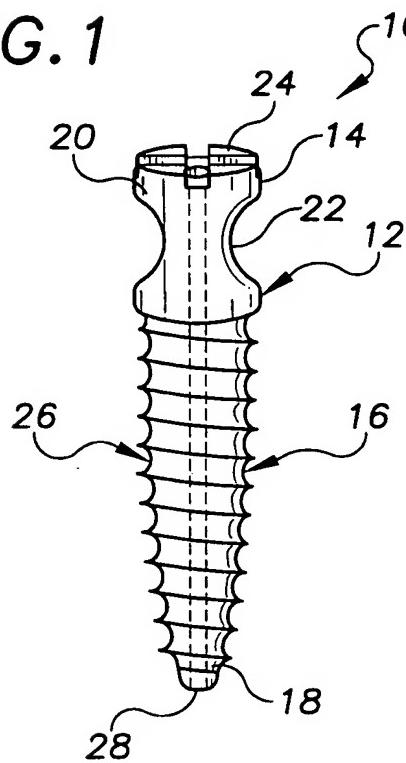

FIG. 2

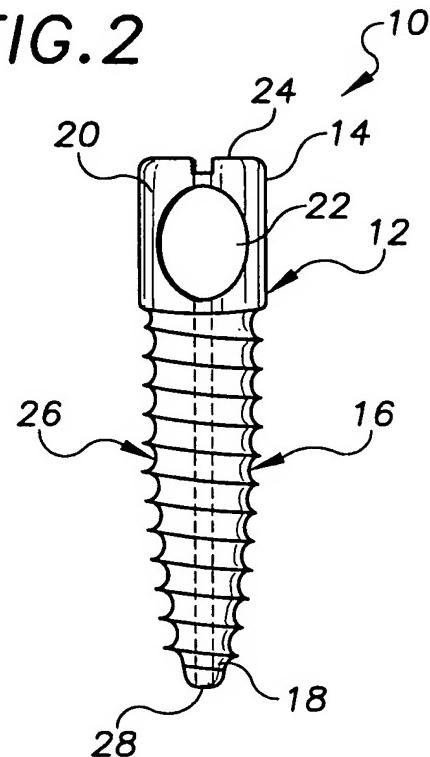

FIG. 3

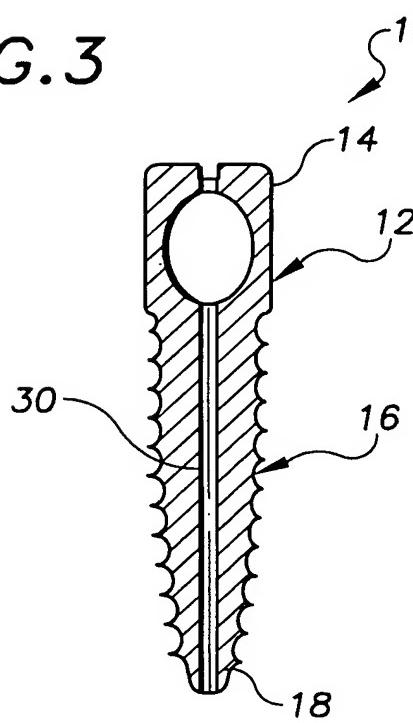

FIG. 4

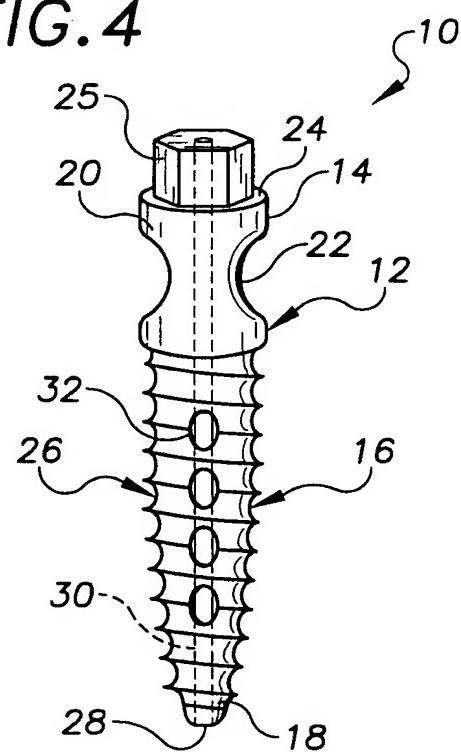

FIG.5

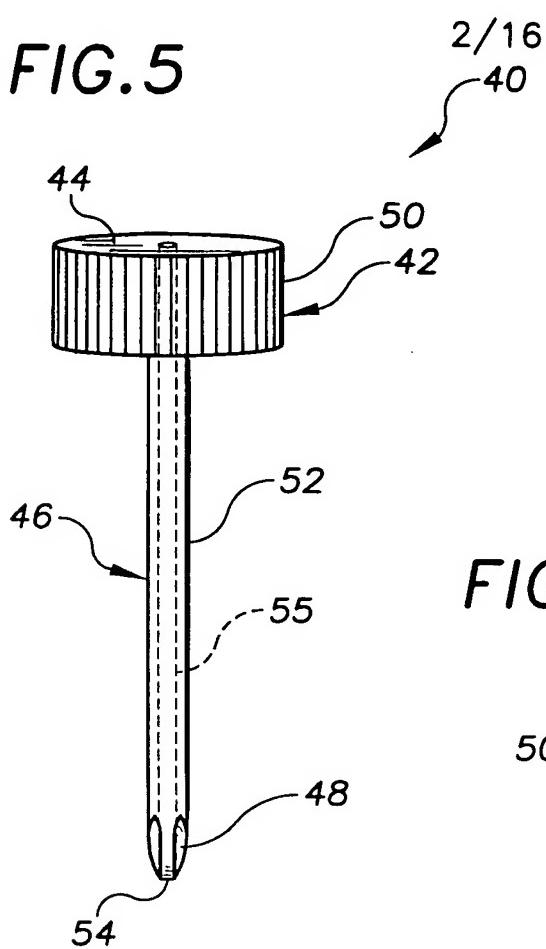

FIG.6

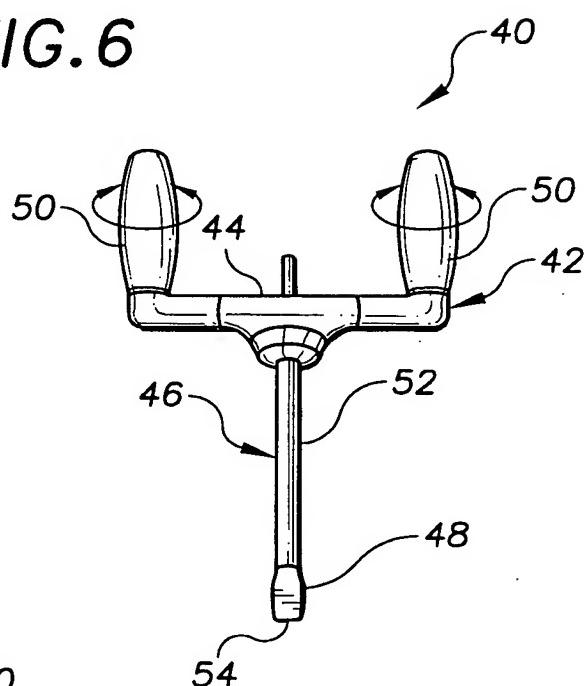

FIG.7

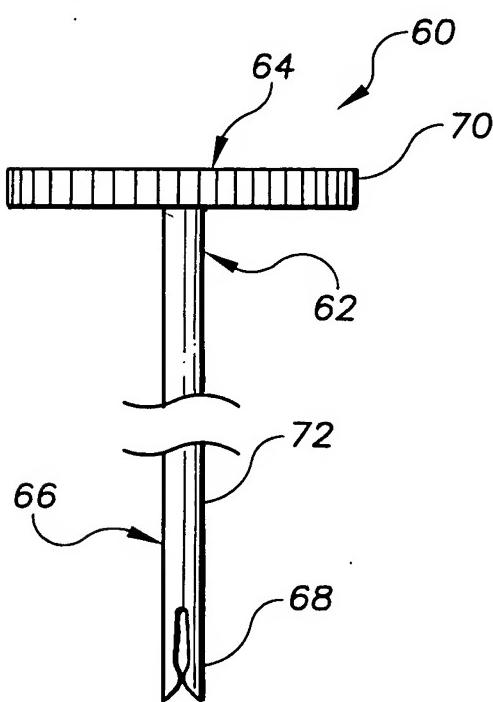

FIG.8

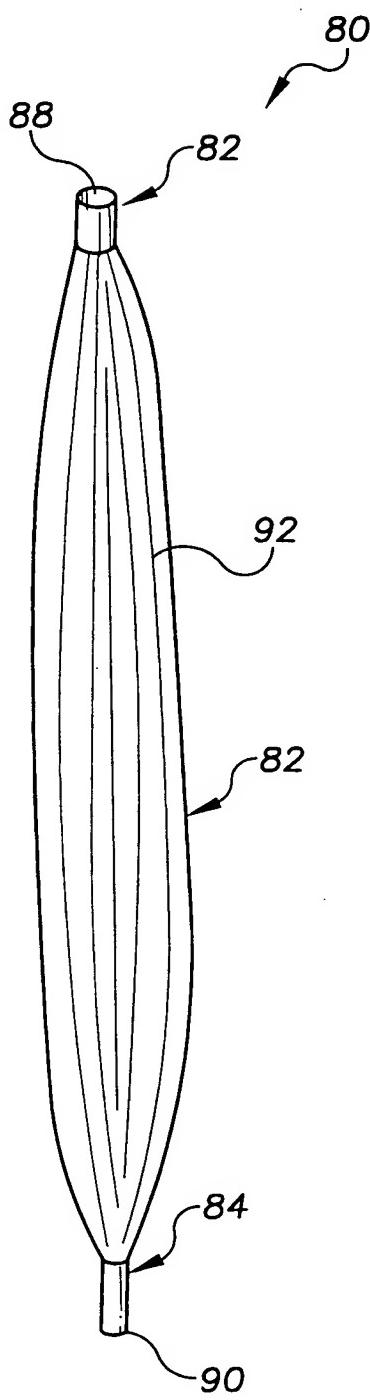

FIG.9



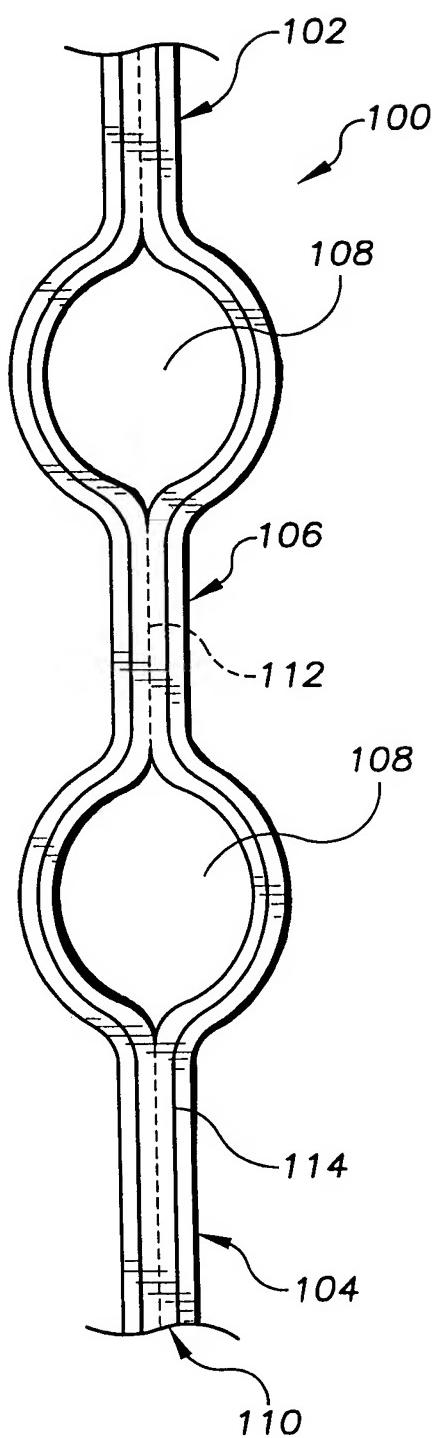

4/16

FIG. 10



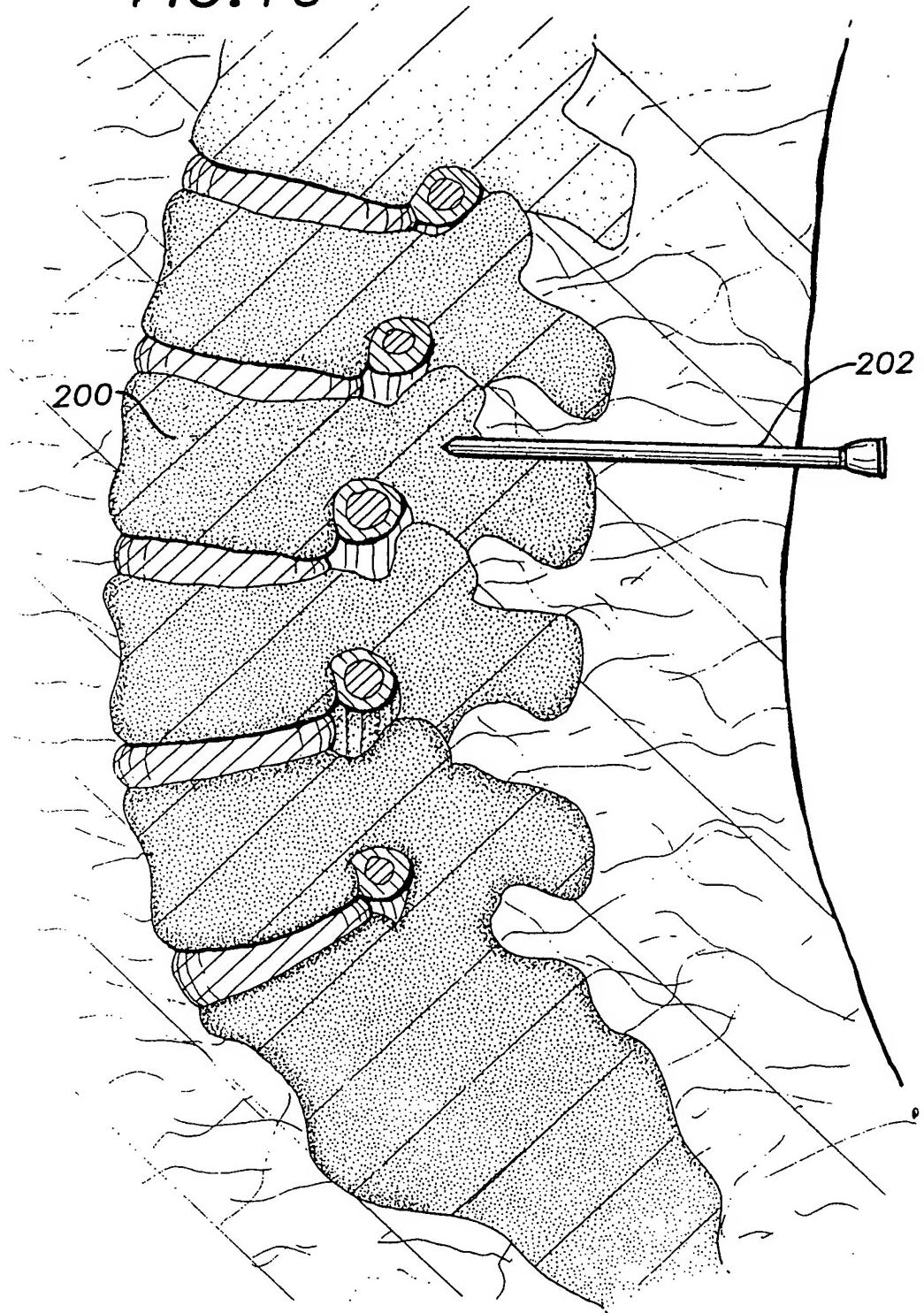

5/16

FIG. 11



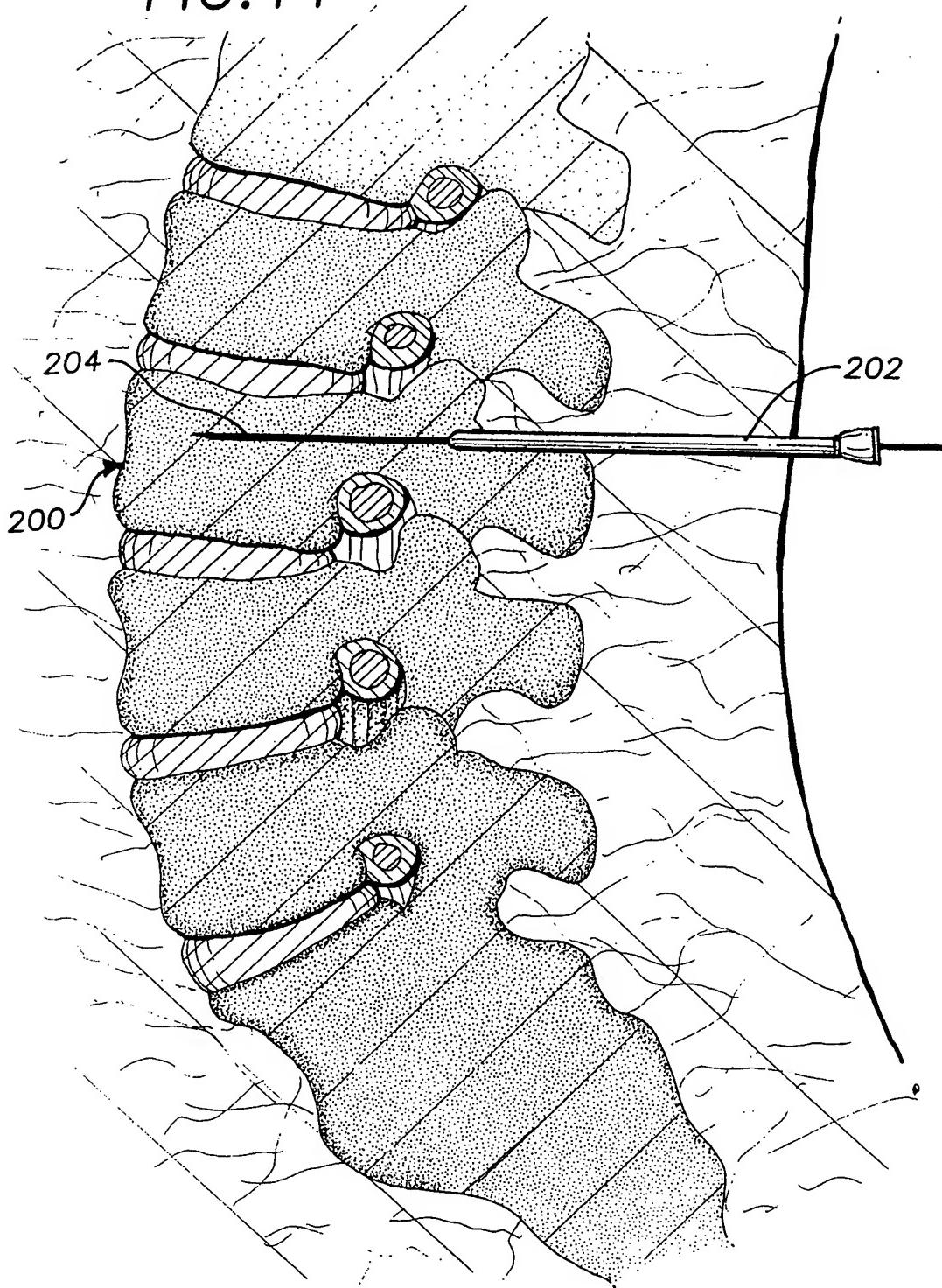

6/16

FIG. 12



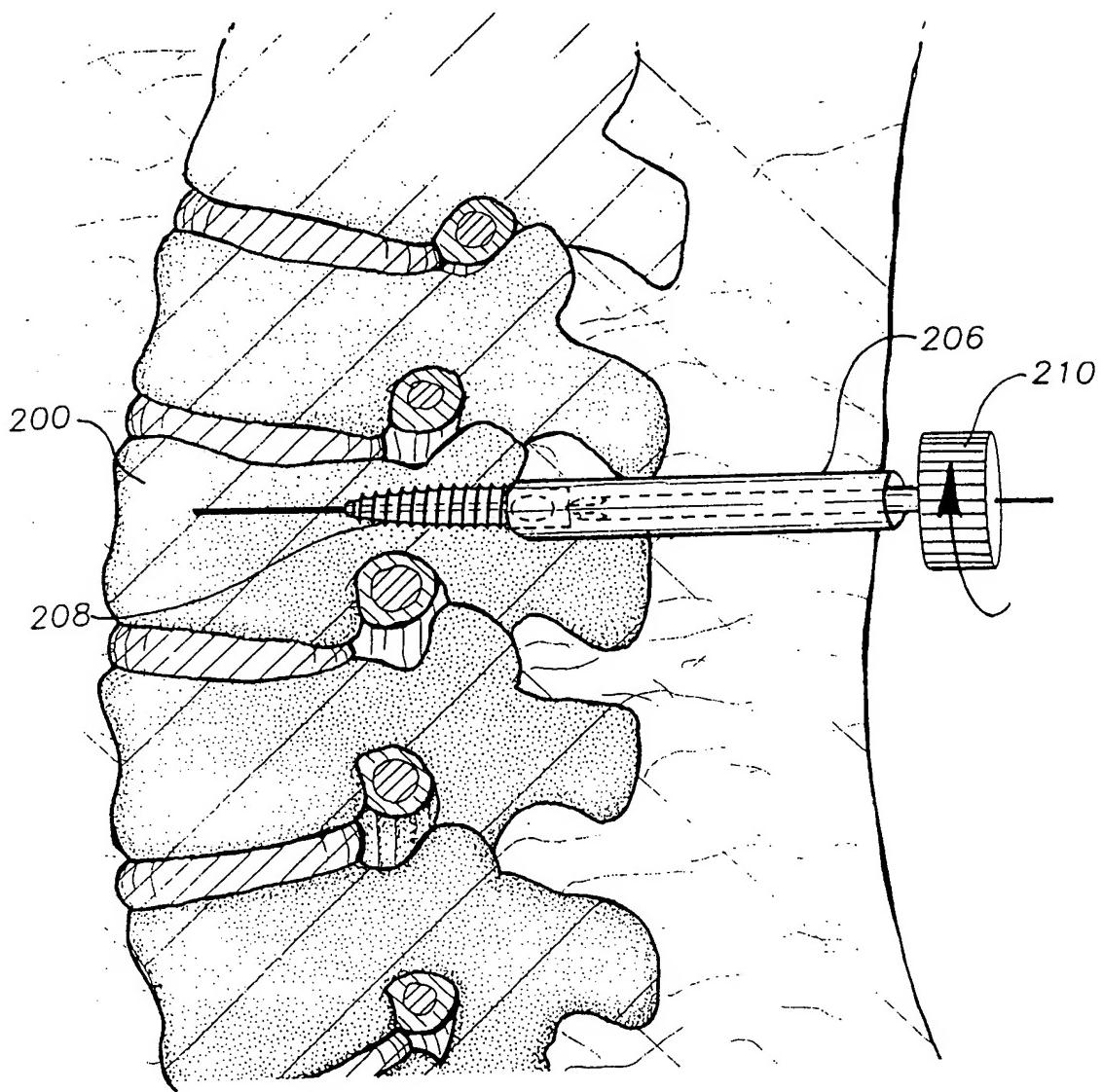

7/16

FIG. 13



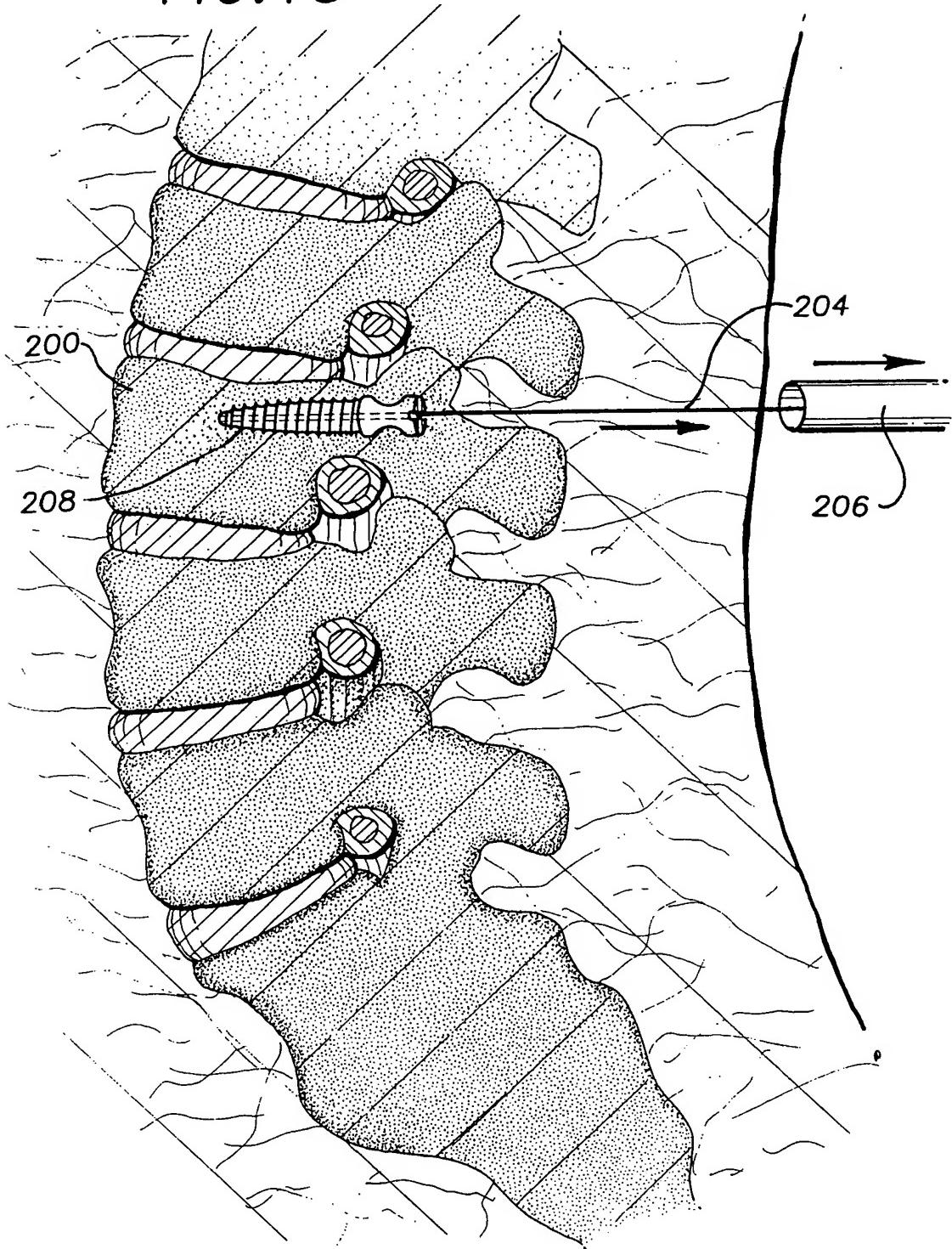

8/16

FIG. 14

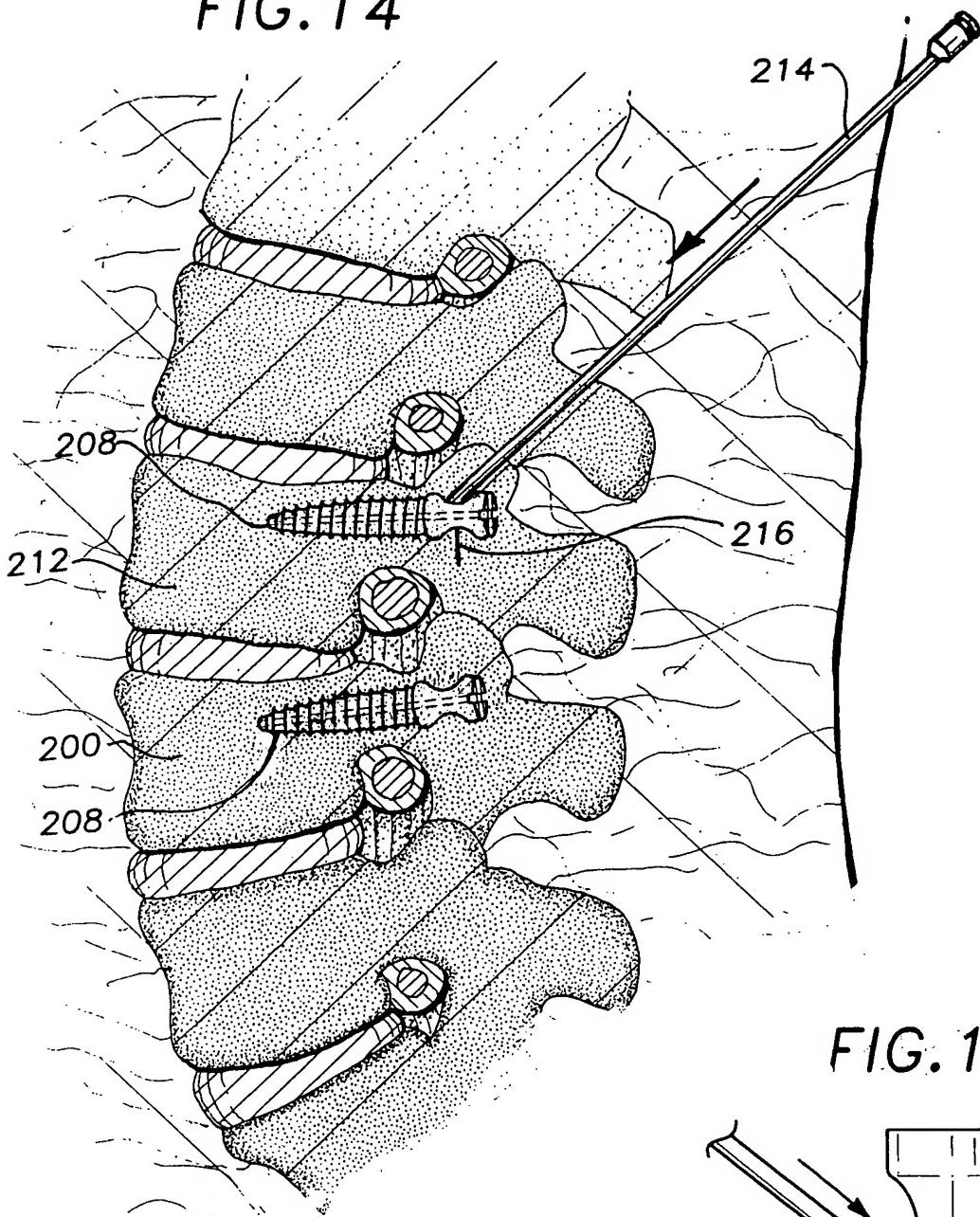

FIG. 15



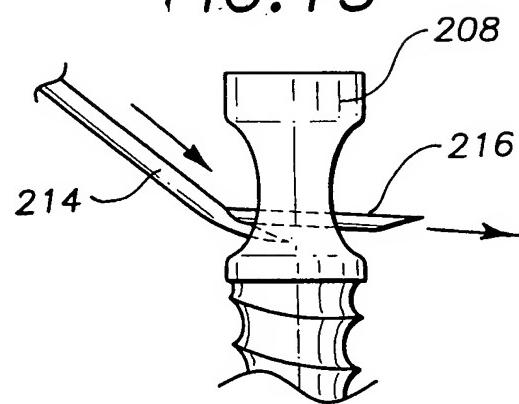

9/16

FIG. 16



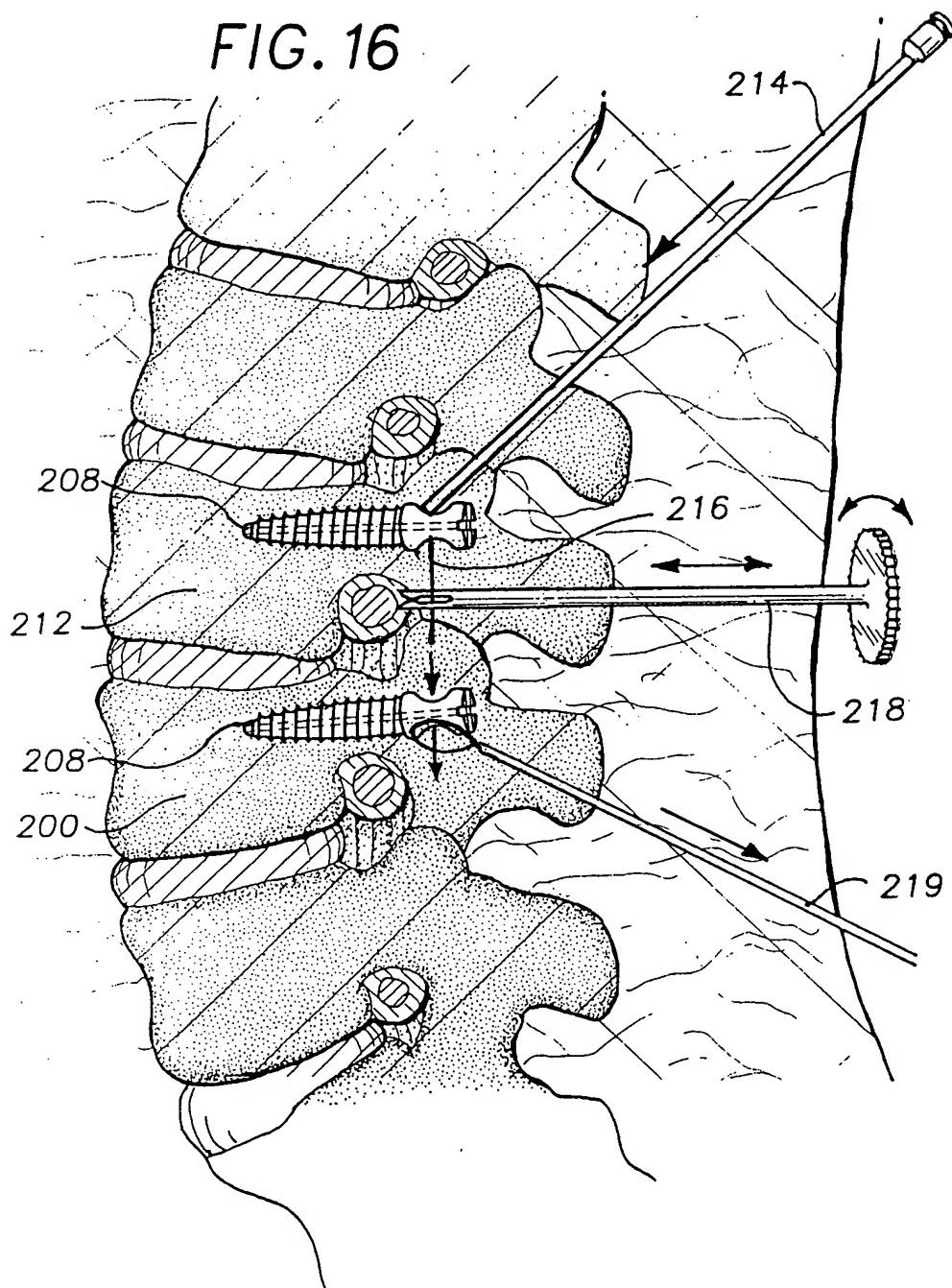

PERCUTANEOUS VERTEBRAL FUSION SYSTEM
George P. Teitelbaum
Appl. No.: Unknown Atty Docket: VLINK.002DVI

10/16

FIG. 17



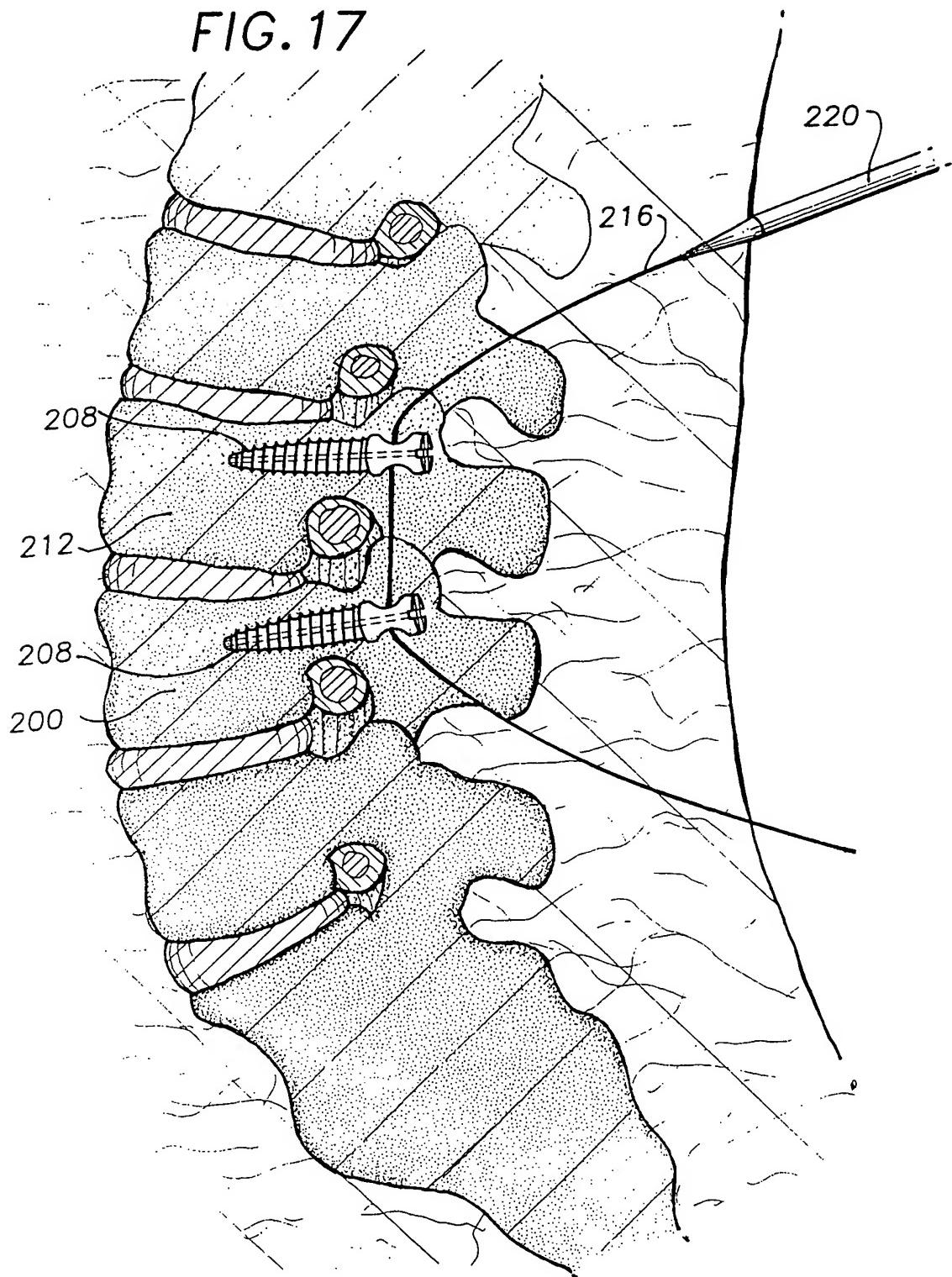

PERCUTANEOUS VERTEBRAL FUSION SYSTEM
George P. Teitelbaum
Appl. No.: Unknown Atty Docket: VLINK.002DVI

11/16

FIG. 18



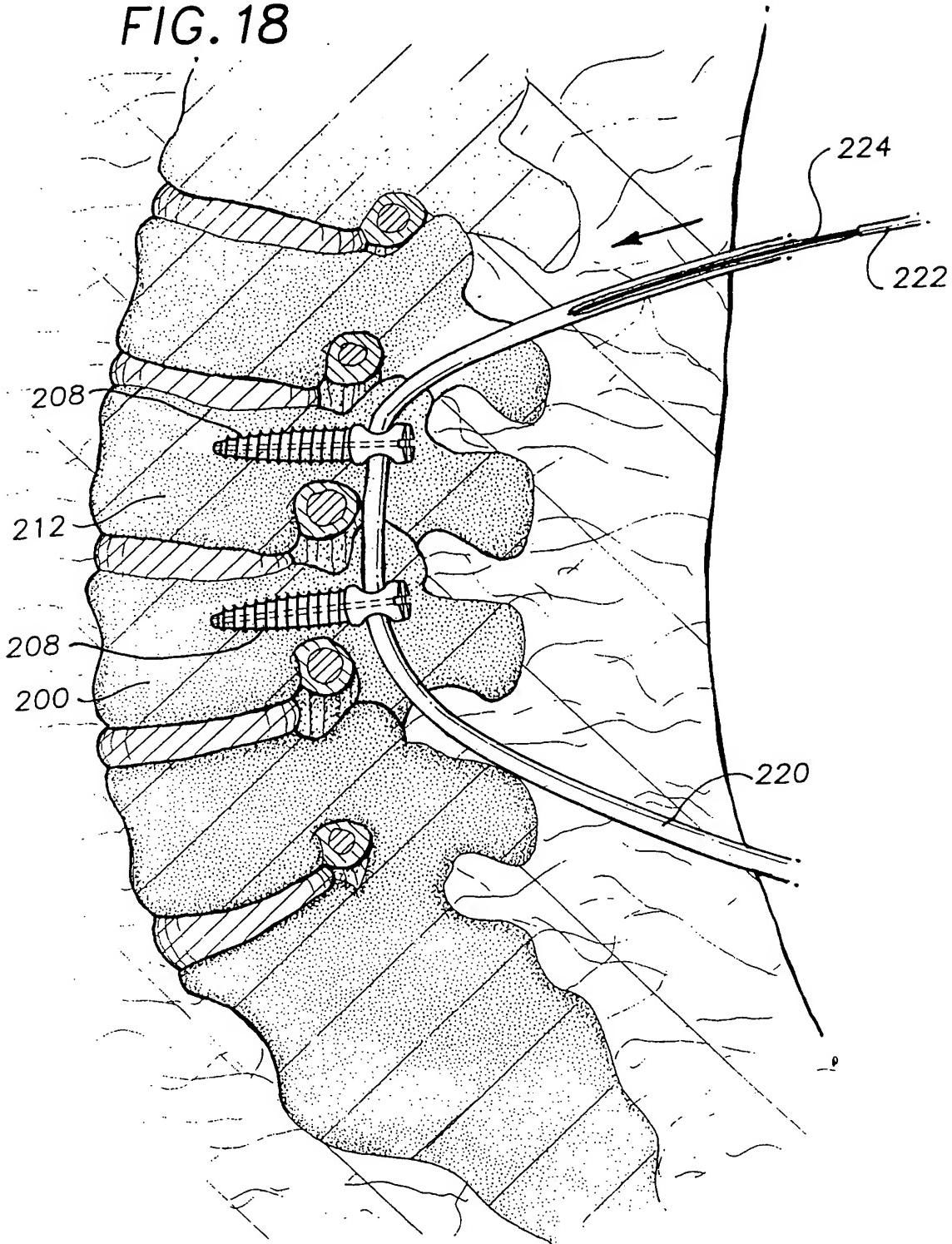

12/16

FIG. 19



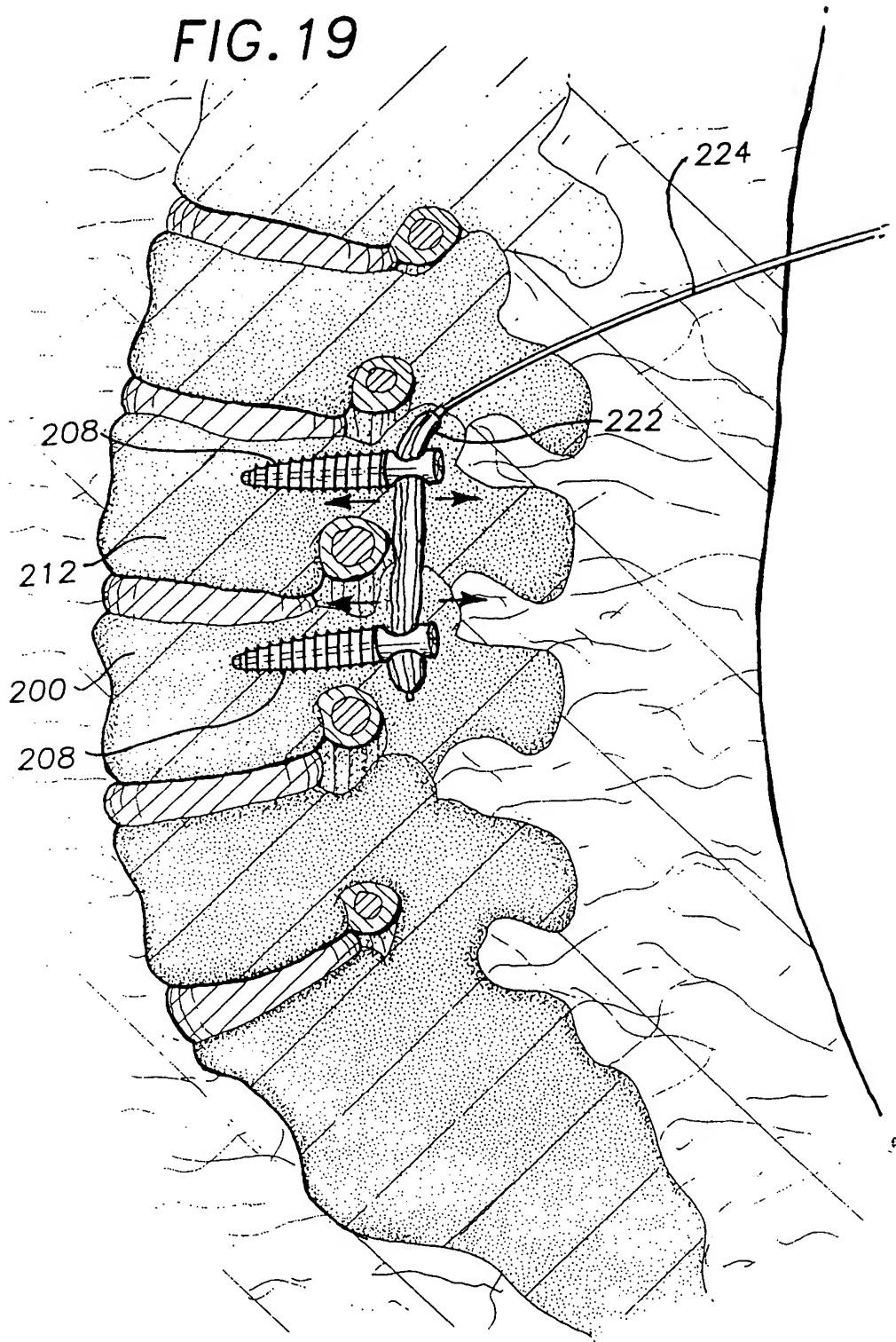

13/16

FIG.22



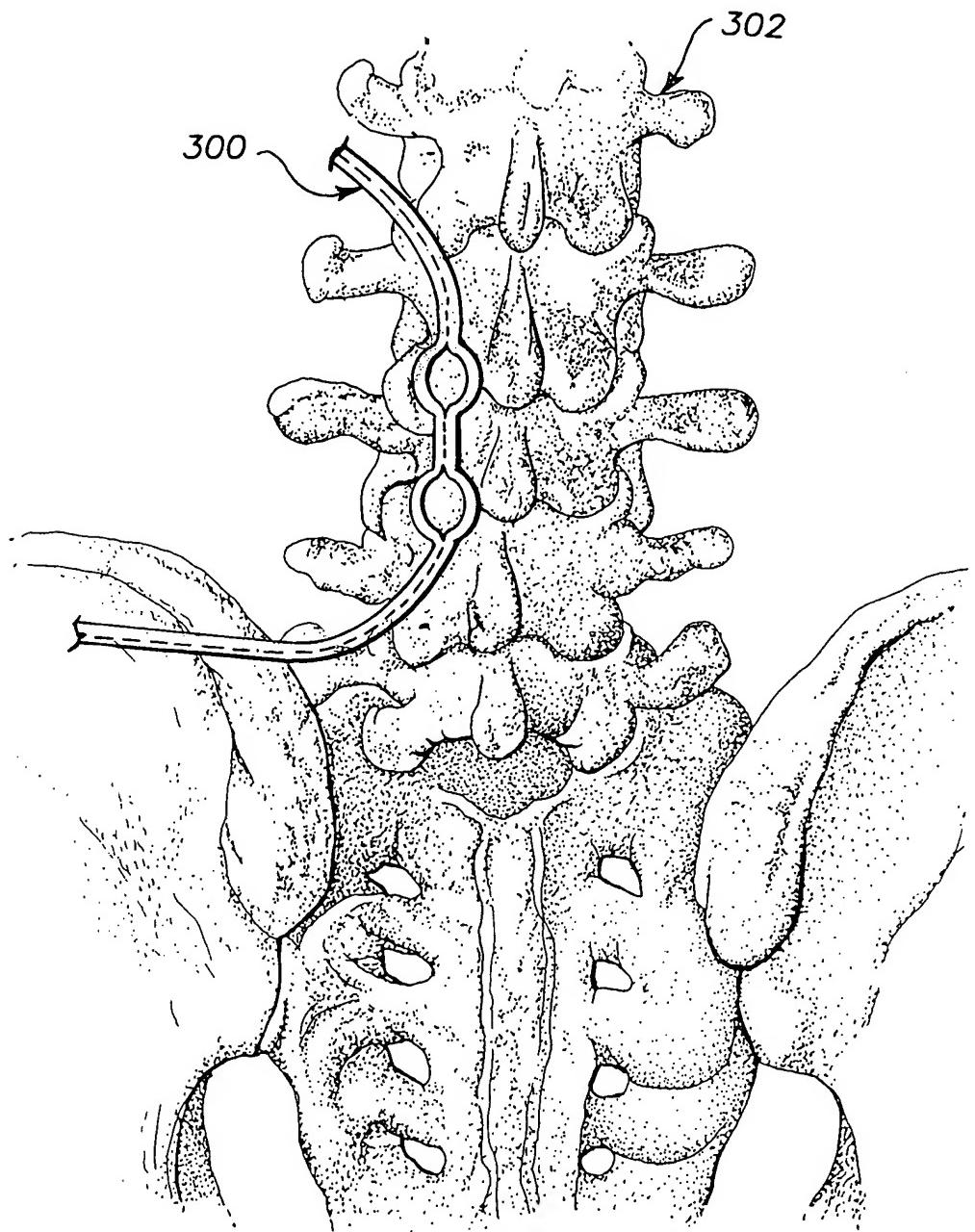

14/16

FIG. 20

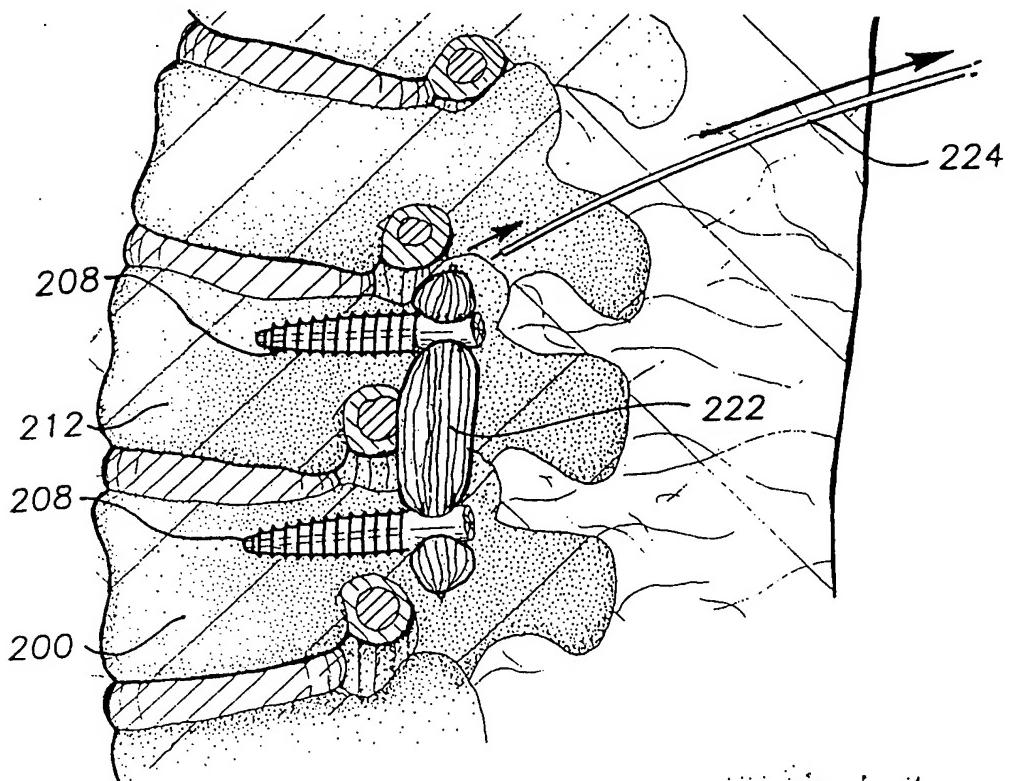

FIG. 21



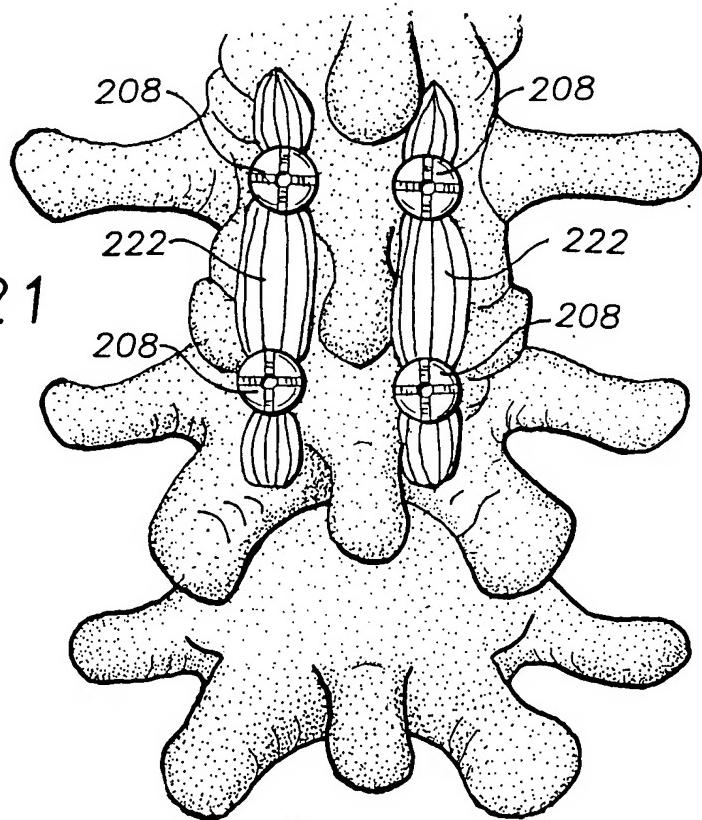

15/16

FIG. 23



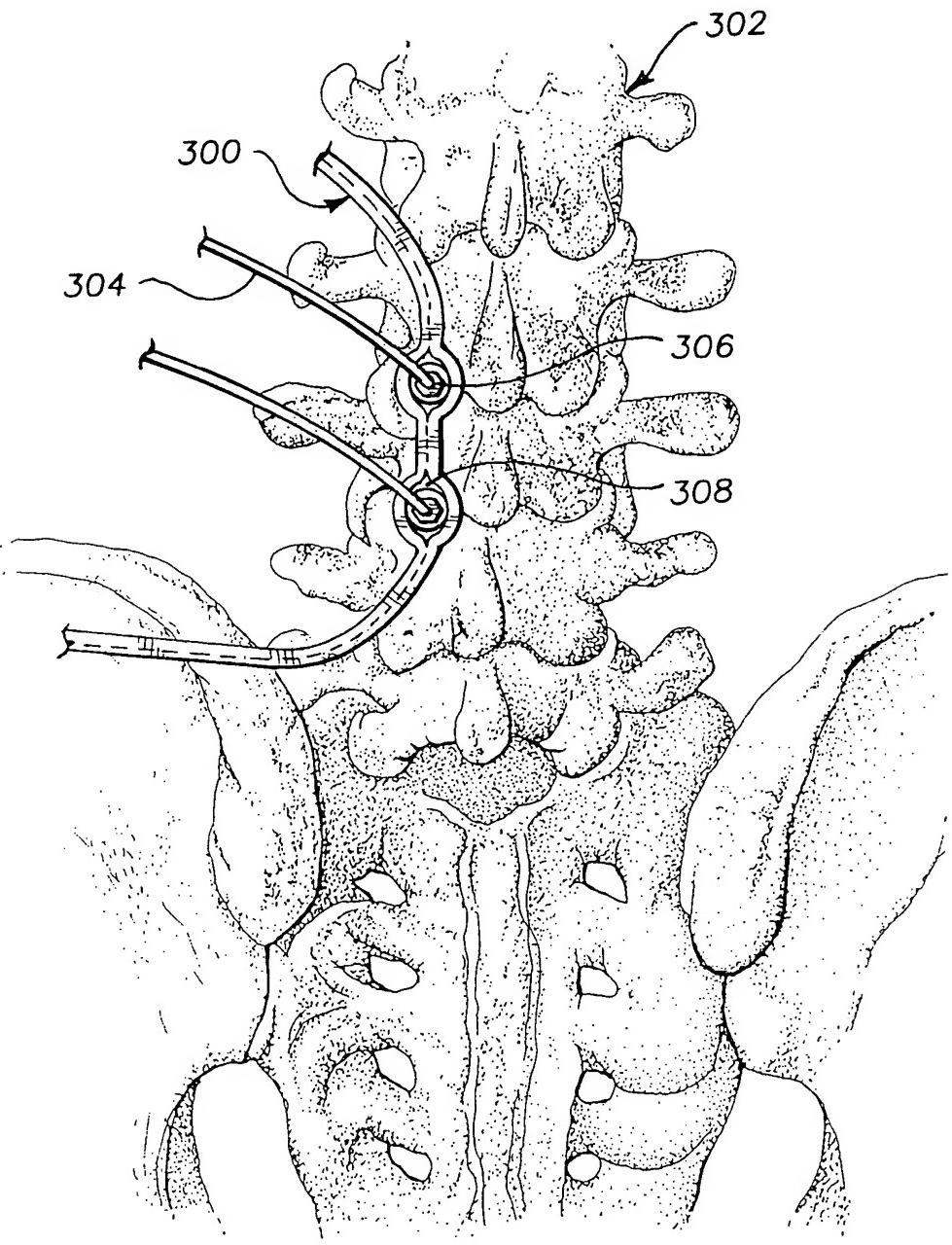

16/16

FIG. 24

